



Carotid Duplex Report

Patient Name: THOMAS, OLIVIA
DOB: 3-Feb-97

Physician: SCANLAN
Exam Date: 9-Apr-21

Right	ICA	CCA
*PSV:	114	97
*EDV:	33	23
RICA STENOSIS:	< 20%	

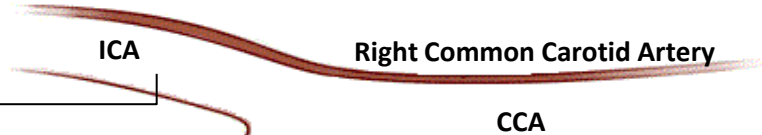

Left	ICA	CCA
*PSV:	103	70
*EDV:	30	13
LICA STENOSIS:	< 20%	

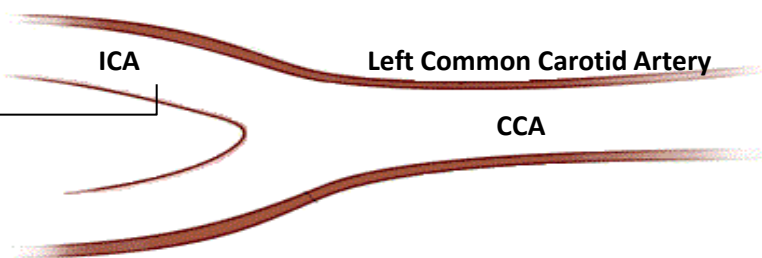

Left Vertebral Artery
Velocity: 25
Direction: Antegrade

Right Vertebral Artery
Velocity: 40
Direction: Antegrade

Vertebral Artery



COMMENT: Dynamic ultrasound scanning of the neck was performed with carotid duplex (Doppler & B-Mode ultrasound) arterial analysis including color flow and spectral analysis; Impression: Normal bilateral carotid duplex ultrasound exam.

Physicians Signature: _____



